

The Journal of Threatened Taxa (JoTT) is dedicated to building evidence for conservation globally by publishing peer-reviewed articles online every month at a reasonably rapid rate at www.threatenedtaxa.org. All articles published in JoTT are registered under Creative Commons Attribution 4.0 International License unless otherwise mentioned. JoTT allows unrestricted use, reproduction, and distribution of articles in any medium by providing adequate credit to the author(s) and the source of publication.

# Journal of Threatened Taxa

Building evidence for conservation globally

www.threatenedtaxa.org ISSN 0974-7907 (Online) | ISSN 0974-7893 (Print)

## **SHORT COMMUNICATION**

## PIROPLASMOSIS IN A CAPTIVE GRANT'S ZEBRA EQUUS QUAGGA BOEHMI (MAMMALIA: PERISSODACTYLA: EQUIDAE) - A CASE STUDY

Sarat Kumar Sahu, Niranjana Sahoo, Bijayendranath Mohanty & Debabrat Mohapatra

26 April 2020 | Vol. 12 | No. 5 | Pages: 15646–15650 DOI: 10.11609/jott.4411.12.5.15646-15650





For Focus, Scope, Aims, Policies, and Guidelines visit https://threatenedtaxa.org/index.php/JoTT/about/editorialPolicies#custom-0 For Article Submission Guidelines, visit https://threatenedtaxa.org/index.php/JoTT/about/submissions#onlineSubmissions For Policies against Scientific Misconduct, visit https://threatenedtaxa.org/index.php/JoTT/about/editorialPolicies#custom-2 For reprints, contact <ravi@threatenedtaxa.org>

The opinions expressed by the authors do not reflect the views of the Journal of Threatened Taxa, Wildlife Information Liaison Development Society, Zoo Outreach Organization, or any of the partners. The journal, the publisher, the host, and the partners are not responsible for the accuracy of the political boundaries shown in the maps by the authors.

Publisher & Host



Member



ISSN 0974-7907 (Online) | ISSN 0974-7893 (Print)

DOI: https://doi.org/10.11609/jott.4411.12.5.15646-15650

#4411 | Received 17 July 2018 | Final received 09 March 2020 | Finally accepted 28 March 2020

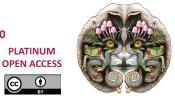

PLATINUM

## Piroplasmosis in a captive Grant's Zebra Equus guagga boehmi (Mammalia: Perissodactyla: Equidae) - a case study

Sarat Kumar Sahu 🔟, Niranjana Sahoo 🐌, Bijayendranath Mohanty 🐌 & Debabrat Mohapatra 🍅

<sup>1,4</sup> Nandankanan Zoological Park, Po-Barang, Khordha District, Odisha 754005, India.

<sup>2</sup> Department of Preventive Veterinary Medicine and Epidemiology, College of Veterinary Science & Animal Husbandry,

Odisha University of Agriculture & Technology, Unit-8, Surya Nagar, Bhubaneswar, Odisha 751003, India.

<sup>3</sup> Department of Veterinary Parasitology, College of Veterinary Science & Animal Husbandry, Odisha University of Agriculture &

Technology, Unit-8, Surya Nagar, Bhubaneswar, Odisha 751003, India.

<sup>1</sup>sahu.sarat77@gmail.com (corresponding author), <sup>2</sup>niranjanasahoo@hotmail.com, <sup>3</sup>bijayendranath@gmail.com,

<sup>4</sup>debabrat73@gmail.com

Abstract: An apparently healthy 21/2-year-old male Grant's Zebra weighing approximately 200kg located at Nandankanan Zoological Park, Odisha, India, procured from Zoological Centre, Tel Aviv- Ramat Gan, Israel during September 2015 was noticed in a sitting position making frequent attempts to get up. The zebra was immobilised the same day with a combination of 1.96mg etorphine hydrochloride, 8.0mg of acepromazine and 40.0mg of xylazine hydrochloride to facilitate diagnosis and treatment. Clinical examinations did not reveal any signs suggestive of disease or disorder of the musculoskeletal system. Microscopic examination of blood smears stained in Giemsa's stain revealed the presence of intra-erythrocytic inclusions, either single or pairs, suggestive of haemoprotozoans, i.e., B. caballi and/ or T. equi. The zebra was administered with two divided doses of imidocarb injection @4.0mg/kg b.wt. deep intramuscularly in the neck region with supportive therapy. Progressive improvement in posture, gait, and appetite were noticed following 24h of medication. Three more doses of imidocarb were administered at 72h intervals, each time after immobilisation.

Keywords: Babesia caballi, imidocarb, immobilisation, sub-clinical carriers, Theileria equi.

'Equine piroplasmosis', a tick borne haemoparasitic disease of Equidae (horses, mules, donkeys, and zebras), is widely distributed across the globe including tropical and subtropical areas, and some temperate zones (Alhassan et al. 2005; Acici et al. 2008). Piroplasmosis is prevalent amongst Burchell's Zebra Equus quagga burchellii and Cape Mountain Zebra Equus zebra zebra in southern Africa (Lampen et al. 2009; Bhoora et al. 2010). It is caused by two morphologically distinct intra erythrocytic protozoans, viz., Theileria equi (formerly known as Babesia equi) and/or Babesia caballi. T. equi infection having shorter incubation period is more pathogenic than B. caballi (de Waal & van Heerden 2004). The disease appears in acute, sub-acute, and chronic forms with signs of fever, anaemia, icterus, hepatomegaly, edema, intravascular haemolysis, and haemoglobinuria. Mortality may reach up to 50% (de Waal 1992). Laminitis is one of the clinical signs of secondary complications (de Waal 1992). Antiprotozoan drugs are quite effective in bringing clinical recovery but fail to make the infected animal sterile. Hence, infected animals may remain life-long carriers of T. equi infections while B. caballi for up to four years (de Waal

Editor: Rajeshkumar G. Jani, Anand Agricultural University, Anand, India.

Competing interests: The authors declare no competing interests.

Date of publication: 26 April 2020 (online & print)

Citation: Sahu, S.K., N. Sahoo, B. Mohanty & D. Mohapatra (2020). Piroplasmosis in a captive Grant's Zebra Equus guagga boehmi (Mammalia: Perissodactyla: Equidae) - a case study. Journal of Threatened Taxa 12(5): 15646–15650. https://doi.org/10.11609/jott.4411.12.5.15646-15650

Copyright: © Sahu et al. 2020. Creative Commons Attribution 4.0 International License. JoTT allows unrestricted use, reproduction, and distribution of this article in any medium by providing adequate credit to the author(s) and the source of publication.

Funding: This study is a part of normal healthcare activity of the zoo (Nandankanan Zoological Park) which is under the control of 'Forest and Environment Department, Government of Odisha'. No separate fund has been received from any agency for this study.



Acknowledgements: The authors express their deep sense of thanks and gratitude to the Director, Nandankanan Biological Park, Forest and Environment Department, Government of Odisha, for his kind support during the entire period of study.

#### Piroplasmosis in a captive Grant's Zebra

& van Heerden 2004). Thirty species of ixodid ticks of the genera *Dermacentor*, *Hyalomma*, and *Rhipicephalus* have been identified as vectors (de Waal 1992). It is also not possible to distinguish between *T. equi* and *B. caballi* infections based on clinical signs alone and mixed infections do occur (de Waal 1992). Available literature is silent about documentation of these infections amongst Grant's Zebras in Indian zoos. The present case describes a case report of Piroplasmosis in a Grant's Zebra Equus quagga boehmi at Nandankanan Zoological Park.

## **Case history**

On 28 December 2016 (15.30h Indian time), a 2½year old apparently healthy male Grant's Zebra (approx. body weight 200kg) of Nandankanan Zoological Park (NKZP) was noticed in a sitting position making repeated attempts to get up. But the zebra failed to bear its weight on the hind limbs. When approaching close to the animal, it moved with difficulty and dragged its right hind limb fetlock on the ground. Initial attempt with an intramuscular injection of NSAID (non-steroid anti-inflmmatory drug) of 10ml Melonex Power (M/S Intas pharmaceuticals Ltd, Ahmedabad, Gujarat, India) through a blow pipe did not result in any remission even after three hours post-administration.

Four zebras (two males + two females) including the present ailing one were procured from Zoological Center, Tel Aviv- Ramat Gan, Israel. As per health records, the zebras were apparently healthy during the time of procurement as well as on arrival at Nandankanan Zoological Park on 13 September 2015. The zebras were kept in 'pre-export' quarantine at Ramat Gan, Israel for a period of 30 days. During the quarantine period at Israel, they were screened against *Theileria equi* and *Babesia caballi* by complement fixation test (CFT) and test reports were negative for both. At NKZP, these zebras were housed in an open air exhibit enclosure of 3,510m<sup>2</sup> area.

Of these four zebras, two females died on 20 August 2016 and 29 October 2016 with the predominant signs of limping in one or more limbs that continued for a period of 20–60 days in spite of supportive treatment consisting of nervine stimulants, NSAID, and broad spectrum antibiotics (BSA), all given with the help of a blow pipe. Further investigations could not be initiated due to non-availability of supporting facilities during that concerned period.

Earlier painful experience of casualties in two valuable animals triggered efforts to immobilise the sick zebra in the late evening (20.00h) to extend all possible therapeutic measures.

## **Clinical investigation**

The zebra was darted using a drug mixture of 0.8ml of large animal immobilon (Novartis Animal Health, UK Limited, Frimley, South Africa) containing 1.96mg etorphine hydrochloride & 8.0mg of acepromazine and 0.4ml of Xylazil 100 (Troy Lab Pty Ltd, 35 Glendenning Road, Australia) containing 40.0mg of xylazine hydrochloride. This drug mixture was administered intramuscularly to the thigh muscle through 'Dist-Inject Syringe Projector Mod30N' from a distance of about 10m using a blue cartridge.

Detailed clinical examination was carried out including examination of hooves, joints, and other vulnerable body regions. Blood samples were collected with anticoagulants (EDTA & fluoride) and clot activator in three different sterile vials for further investigation.

Laboratory investigation was performed the same night with respect to haemato-biochemical and parasitological examinations to initiate a specific line of treatment. Blood smears were stained with Giemsa's stain and examined under oil immersion with the objective to detect haemoparasite. It revealed the presence of pear/ oval shaped intra-erythrocytic inclusions, either single or pairs, suggestive of *Babesia* organism. Haematobiochemical parameters with respect to Hb, TLC, DLC, sodium, potassium, ALP, AST, total protein, urea, creatinine, cholesterol, bilirubin, glucose, triglyceride, calcium, magnesium, and phosphorus were carried out following standard procedures (Table 1).

#### Treatment

The sick zebra was administered Imicarb 8.0ml (M/S Sava Health Care Ltd. Sava House, Pune, India) deep i/m in two equally divided doses at the neck muscle. The dose was calculated @4.0mg imidocarb per kg body weight. Additional treatment included 1L Lactated Ringer's and 1L 5% dextrose, 2.0g Tazar (Piperacillin and Tazobactum from M/S Lupin Limited, Mumbai, India) and 15ml Optineurone (M/S Lupin Ltd, Gujarat, India).

The zebra was reversed after 40min of induction by intravenous injection of 0.8ml of large animal revivon (Novartis Animal Health) that contained 2.6mg of diprenorphine hydrochloride and 0.5ml Reverzine (Bomac Pty Limited, Hornsby, NSW 2077) that contained 5.0mg of yohimbine hydrochloride. All the activities were accomplished under artificial electric flood light (Image 1).

As a supportive therapy, the zebra was provided with mineral mixture (Bestomin Gold, Provimi Animal Nutrition India Pvt Ltd.) @ 30g/day, calcium granules (Orcal-P, TTK Healthcare Limited, Chennai, India) @ 50g/

|                      | Haemato-biochemical values on different<br>days of treatment |           | Reference values        |
|----------------------|--|-----------|-------------------------|
| Parameters           | 28.xii.2016  | 01.i.2017 | (Radostits et al. 2006) |
| Haemoglobin (g%)     | 15.5   | 15.4      | 11-19                   |
| TLC (cu mm)          | 14,350   | 11,600    | 5400-14300              |
| DLC(%)               | ·  |           |                         |
| Neutrophil           | 78   | 70        | 52-70                   |
| Eosinophil           | 02   | 01        | 0-7                     |
| Lymphocyte           | 18   | 26        | 21-42                   |
| Monocyte             | 02   | 03        | 0-6                     |
| Sodium (mEq/L)       | 134.5  | 131.6     | 132-146                 |
| Potassium (mEq/L)    | 4.1  | 4.0       | 3.0-5.0                 |
| ALP (IU/L)           | 225.6  | 210.9     | 140-4003                |
| ALT (IU/L)           | 6.0  | 5.8       | 3.0-23                  |
| Total Protein (g/dl) | 6.5  | 6.4       | 6.0-7.7                 |
| Urea (mg/dl)         | 59.7   | 70.2      | 10-24                   |
| Creatinine (mg/dl)   | 1.81   | 1.25      | 0.9–1.9                 |
| Cholesterol (mg/dl)  | 132.9  | 107.4     | 46-180                  |
| Bilirubin (mg/dl)    | 0.95   | 1.01      | 1.0-2.0                 |
| Glucose (mg/dl)      | 163.0  | 102.1     | 75–115                  |
| Triglyceride (mg/dl) | 67.5   | 67.5      | 4.0-44.0                |
| Calcium (mg/dl)      | 12.1   | 11.1      | 11.2-13.6               |
| Magnesium (mg/dl)    | 2.2  | 2.2       | 2.2–2.8                 |
| Phosphorous (mg/dl)  | 3.7  | 4.1       | 3.1–5.6                 |



Image 1. Ailing Grant's Zebra after recovery from anaesthesia on 28.xii.2016 night. © Nandankanan Zoological Park.

day and a commercially available herbal antirheumatic preparation (R-Compound from M/S Alarsin Pharmaceuticals, Mumbai, India) @ 10 tablets per day in its concentrate feed for a period of three months.

The sick zebra was segregated from the other male zebra to facilitate treatment and monitoring. Based on the literature (Radostits et al. 2006), three more doses of imidocarb injections were administered with the same dose and route at 72h intervals. Blood samples were also collected during the post-treatment period to record haemato-biochemical alterations.

## **RESULTS AND DISCUSSION**

The severity of clinical signs shown by the ailing zebra coupled with the earlier tragic end of two other zebras in the same enclosure warranted immediate intervention. Etorphine used in this case is the most recommended drug to immobilise the zebra. The drug combination, i.e., Etorphine, Acepromazine, and Xylazine were also used previously by different workers to immobilise zebras (Walzer 2003; Senthilkumar et al. 2005; Nath et al. 2012). Following tranquilisation the zebra started showing signs of anaesthesia four minutes post-injection period and complete immobilisation was achieved in seven minutes.

Clinical signs of equine piroplasmosis are often nonspecific. It may be confused with a variety of other viral diseases like equine influenza, encephalosis virus infection and equine infectious anaemia. The haematobiochemical parameters analysed in the present case were found to be within reference range (Table 1). This showed the absence of any of the viral infections described above. Clinical examinations did not reveal any appreciable musculo-skeletal disorders or deformity correlating clinical signs exhibited by the zebra. Body

#### Piroplasmosis in a captive Grant's Zebra



Image 2. Ailing Grant's Zebra in standing posture on 01.i.2017. © Nandankanan Zoological Park

vitals like rectal temperature, respiration, and heart rate were recorded as 99.3°F, 12 breaths/minute, and 70 beats/minute, respectively. Both rectal temperature and respiration rates were within the normal range. Heart beats were on a higher side as against the reference value of 28–40 bpm. This transient increase could be correlated with the excitement during pre and post tranquillisation procedure.

Anaemia and haemoglobinuria which is marked in case of *T. equi* infection (Soulsby 1982) was not seen here and posterior paralysis found in this case is common to *B. caballi* infection and not found in *T equi* infection (Soulsby 1982).

Blood smear examination revealed the presence of pear/oval shaped intra-erythrocytic inclusions, either single or pairs (Image 3), suggestive of haemoprotozoans, i.e., *B. caballi* and/or *T. equi*. No tetrads/ maltese cross, specific for *T. equi*, (Soulsby 1982) were noticed here. Clinical signs coupled with parasitological examination confirmed the case to be equine piroplasmosis and more likely to be *B. caballi* infection. This corroborated the earlier report of Zweygarth et al. (2002) who detected both *B. caballi* and *T. equi* in zebras from two national parks in South Africa.

The present report is substantiated by the fact that *Theileria equi* and *Babesia caballi* infections are endemic in Israel (Levi et al. 2018). Most of the infected animals (equids) may remain as sub-clinical carriers of these parasites with no clinical signs and act as a source of infection (Friedhoff & Soulè 1996). Though these zebras were tested negative against *B. caballi* & *T. equi* through complement fixation test during pre-export quarantine period at Israel, the possibility of carrier state can't be ruled out as documented by Radostits et al. (2006) and

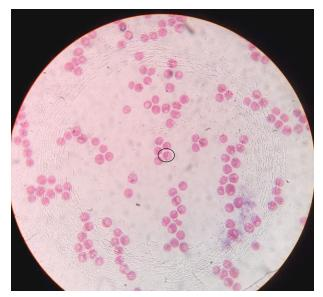

Image 3. Blood smear (Giemsa's stain) of an 2½-year-old male Grant's Zebra showing pyriform intra-erythrocytic *Babesia* sp. in pair or single under oil immersion objective. © Department of Veterinary Parasitology.

the zebra is suspected to have carried *B. caballi* and/or *T. equi* from Israel in sub-clinical stage.

Several techniques/tests are employed for the diagnosis of equine piroplasmosis that include clinical signs, direct demonstration of parasites in blood smears, serological assays, cell-culture, and PCR assays, however, the present diagnosis is based on the clinical signs, blood smear examination, and response to treatment. Advanced molecular techniques couldn't be carried out due to lack of facilities at that time. The clinical signs noticed here, i.e., sudden onset of impaired mobility with posterior paralysis were also akin to observations by other authors (Radostits et al. 2006; Kaandorp 2010).

Drugs available for the treatment of equine piroplasmosis are Diminazene for *B. caballi* and Parvaquone for *T. equi* infections (de Waal 1992). Imidocarb, which is considered to be the safest of all drugs available, is effective in treating clinical cases of both the protozoans (Radostits et al. 2006).

Within 24 hours after administration of the first dose of imidocarb injection, significant improvement was observed with respect to gait, movement, and appetite. The zebra could stand and walk with moderate speed (Image 2). The signs of limping subsided completely and appetite was regained within 72h after the first dose of imidocarb. In order to ensure proper administration of the required drug, the zebra was immobilised every time using the same drug and dose schedule.

This favourable response to imidocarb confirmed

our diagnosis of piroplasmosis. Imidocarb is the most trusted drug for the treatment of equine babesiosis (Radostits et al. 2006; Donnellan & Marais 2009). To the best of our knowledge, this seems to be the first report of the piroplasmosis in Grant's Zebra in Indian zoos.

#### REFERENCES

- Acici, M., S. Umur, T. Guvenc, H.H. Arslan & M. Kurt (2008). Seroprevalence of equine babesiosis in the Black Sea region of Turkey. *Parasitology International* 57: 198–200. https://doi. org/10.1016/j.parint.2007.12.009
- Alhassan, A., W. Pumidonming, M. Okamura, H. Hirata, B. Battsetseg, K. Fujisaki, N. Yokoyama, & I. Igarashi (2005). Development of a single-round and multiplex PCR method for the simultaneous detection of *Babesia caballi* and *Babesia equi* in horse blood. *Veterinary Parasitology* 129: 43–49. https://doi.org/10.1016/j. vetpar.2004.12.018
- Bhoora, R., P. Buss, A.J. Guthrie, B.L. Penzhorn & N.E. Collins (2010). Genetic diversity of piroplasms in Plains Zebra (*Equus quagga burchellii*) and Cape Mountain Zebra (*Equus zebra zebra*) in South Africa. Veterinary Parasitology 174 (1–2): 145–149. https://doi.org/10.1016/j.vetpar.2010.08.014
- de Waal, D.T. (1992). Equine piroplasmosis: a review. British Veterinary Journal 148: 6–14. https://doi.org/10.1016/0007-1935(92)90061-5
- de Waal, D.T. & J. van Heerden (2004). Equine Piroplasmosis, pp. 425–433. In: Coetzer, J.A.W. & R.C. Tustin (eds.). *Infectious Diseases of Livestock*, 2<sup>nd</sup> edition. Oxford University Press, New York.
- Donnellan, C.M.B. & H.J. Marais (2009). Equine piroplasmosis, pp. 333–340. In: Mair, T. S. & R. E. Hutchinson (eds.). *Infectious Diseases* of the Horse. Equine Veterinary Journal Ltd., Ely, Cambridgeshire.

- Friedhoff, K.T. & C. Soulé (1996). An account on equine babesiosis. Scientific and Technical Review of the Office International des Epizooties 15(3): 1191–1201. https://doi.org/10.20506/rst.15.3.972
- Kaandorp, J. (eds.) (2010). Equine Piroplasmosis. Transmissible Diseases Handbook, 4th Edition. IDWG-EAZWV, IDWG Secretariat, Hilvarenbeek, Netherlands, 119pp.
- Lampen, F., R. Bhoora, N.E. Collins & B.L. Penzhorn (2009). Putative clinical piroplasmosis in a Burchell's Zebra (*Equus quagga burchelli*). *Journal of South African Veterinary Association* 80(4): 257–260. https://doi.org/10.4102/jsava.v80i4.223
- Levi, M.M., S. Tirosh-Levy, R. Dahan, D. Berlin, A. Steinman, N. Edery, I. Savitski, B. Lebovich, D. Kowles, C. E. Suarez, G. Beneth & M.L. Mazuz (2018). First detection of diffuse and cerebral *Theileria equi* infection in neonatal filly. *Journal of Equine Veterinary Science* 60: 23–28. https://doi.org/10.1016/j.jevs.2017.10.016
- Nath, I., S. Samantara & S.K. Panda (2012). Deep gluteal abscess in a zebra (Equus burchelli boehmi). Journal of Equine Veterinary Science 32: 201–204. https://doi.org/10.1016/j.jevs.2011.08.022
- Radostits, O.M., C.C. Gay, K.W. Hinchcliff & P.D. Constable (2006). Veterinary Medicine: A Text Book of the Diseases of Cattle, Horses, Sheep, Pigs and Goats, 10<sup>th</sup> edition. Saunders Elsevier, India, 1494pp.
- Senthilkumar, K., R. Thirumurgan & P.N. Khan (2005). Chemical immobilization of Grant's Zebra (*Equus buchelli boehmi*) for examination and treatment of lameness. *Zoos' Print* 20(6): 1914. http://doi.org/10.11609/JoTT.ZPJ.1330a.1914
- Soulsby, E.J.L. (1982). Helminths, Arthropods and Protozoa of Domesticated Animals, 7<sup>th</sup> edition. Bailliere Tindall, London, 809pp.
- Walzer, C. (2003). Equidae, pp. 578–586. In: Fowler, M.E. & R.E. Miller (eds.). Zoo and Wild Animal Medicine, 5<sup>th</sup> edition. Saunders, St. Louis, Missouri, 782pp.
- Zweygarth, E., L.M. Lopez-Rebollar & P. Meyer (2002). In vitro isolation of equine piroplasms derived from Cape Mountain Zebra (Equus zebra zebra) in South Africa. Onderstepoort Journal of Veterinary Research 69(3): 197–200.



15650





The Journal of Threatened Taxa (JoTT) is dedicated to building evidence for conservation globally by publishing peer-reviewed articles online every month at a reasonably rapid rate at www.threatenedtaxa.org. All articles published in JoTT are registered under Creative Commons Attribution 4.0 International License unless otherwise mentioned. JoTT allows allows unrestricted use, reproduction, and distribution of articles in any medium by providing adequate credit to the author(s) and the source of publication.

ISSN 0974-7907 (Online) | ISSN 0974-7893 (Print)

April 2020 | Vol. 12 | No. 5 | Pages: 15535–15674 Date of Publication: 26 April 2020 (Online & Print) DOI: 10.11609/jott.2020.12.5.15535-15674

## www.threatenedtaxa.org

### Article

Prey selection and food habits of the Tiger Panthera tigris (Mammalia: Carnivora: Felidae) in Kalakkad-Mundanthurai Tiger Reserve, southern Western Ghats, India – Bawa Mothilal Krishnakumar, Rajarathinavelu Nagarajan & Kanagaraj Muthamizh Selvan, Pp. 15535–15546

### Communications

Community-based study to demonstrate the presence and local perspectives of the Critically Endangered Chinese Pangolin *Manis pentadactyla* in Zhejiang Wuyanling, China

Hongying Li, Shusheng Zhang, Ji Zhang, Zupei Lei, Fangdong Zheng
 & Peter Daszak, Pp. 15547–15556

#### Field friendly method for wild feline semen cryopreservation

– Gediendson Ribeiro de Araujo, Thyara de Deco-Souza, Letícia Coelho Ferreira Bergo, Leanes Cruz da Silva, Ronaldo Gonçalves Morato, Pedro Nacib Jorge-Neto, Maitê Cardoso Coelho da Silva, Gustavo Guerino Macedo & Tarcízio Antônio Rego De Paula, Pp. 15557–15564

## Habitat structure determines the abundance of the Endangered Sharpe's Longclaw Macronyx sharpei (Aves: Passeriformes: Motacillidae) at Timau montane grasslands in central Kenya – Dominic Kimani, Muchane Muchai, Johnstone Kimanzi, Joseph Mwangi, Wanyoike Wamiti, Samuel Bakari, Bernhard Walter & Peter Njoroge, Pp. 15565–15571

Avifaunal diversity of some selected water bodies of Khanapur Taluka, Belagavi District, Karnataka, India – Harsha D. Neelgund & Girish Kadadevaru, Pp. 15572–15586

Herpetofauna of Shuklaphanta National Park, Nepal
Yam Bahadur Rawat, Santosh Bhattarai, Laxman Prasad Poudyal & Naresh Subedi, Pp. 15587–15611

Varying colour pattern, yet genetically similar: Pebble Crab Seulocia vittata (Stimpson, 1858) (Brachyura: Leucosiidae) from the southeastern coast of India

- Sanjeevi Prakash & Amit Kumar, Pp. 15612-15618

Grasses of Kundadri Hills in the Western Ghats of Karnataka, India – Hanchali Udayashankar Abhijit & Yelugere Linganaik Krishnamurthy, Pp. 15619–15630

## Comparative phytosociological assessment of three terrestrial ecosystems of Wayanad Wildlife Sanctuary, Kerala, India

M. Vishnu Chandran, S. Gopakumar & Anoopa Mathews,
 Pp. 15631–15645

## **Short Communications**

Piroplasmosis in a captive Grant's Zebra Equus quagga boehmi (Mammalia: Perissodactyla: Equidae) - a case study – Sarat Kumar Sahu, Niranjana Sahoo, Bijayendranath Mohanty & Debabrat Mohapatra, Pp. 15646–15650

*Eurylophella karelica* Tiensuu, 1935 (Insecta: Ephemeroptera: Ephemerellidae) – an additional species to the mayfly fauna of Ukraine and notes on distribution of the family in the country – Alexander V. Martynov, Pp. 15651–15654

## Some new records of katydids (Orthoptera: Tettigoniidae) from Uttar Pradesh, India

– Ramesh Singh Yadav & Dharmendra Kumar, Pp. 15655–15660

#### Notes

On the occurrence of Honey Badger *Mellivora capensis* (Mammalia: Carnivora: Mustelidae) in the northern Eastern Ghats of Andhra Pradesh, India

- Vikram Aditya, Yogesh Pasul & Ganesh Thyagarajan, Pp. 15661-15663

Assamese Cat Snake *Boiga quincunciata* (Wall, 1908) (Reptilia: Squamata: Colubridae) - new country record for Bhutan – Lekey Chaida, Abhijit Das, Ugyen Tshering & Dorji Wangdi, Pp. 15664–15667

Loss of Critically Endangered Hawksbill Turtle nesting beach at EGA facility, Abu Dhabi, UAE

– D. Adhavan, Pp. 15668–15670

Meliola elaeocarpicola sp. nov. (Ascomycetes, Meliolales) from Malabar Wildlife Sanctuary in Kerala State, India – Lini K. Mathew & Jacob Thomas, Pp. 15671–15674

## **Publisher & Host**





